http://www.ehu.es/histol-histopathol

## **Invited Review**

## Cerebrovascular amyloidosis: Experimental analysis *in vitro* and *in vivo*

#### L.C. Walker and R.A. Durham

Neuroscience Therapeutics, Parke-Davis Pharmaceutical Research Division, Warner-Lambert Co., Ann Arbor, USA

Summary. With advancing age, the likelihood of Bamyloid deposition in the cerebral vasculature increases, particularly in individuals with Alzheimer's disease. The B-amyloid typically accumulates in the basal lamina of the arteriolar tunica media, and frequently extends into the adjacent neuropil. Cerebrovascular B-amyloid increases the risk of hemorrhagic stroke, and may also play a role in the pathogenesis of AD. Genetic variations have been identified that are causative or risk factors for cerebrovascular B-amyloid, including particular mutations in the genes for ß-amyloid precursor protein, presenilins 1 and 2, and possibly cystatin C, as well as polymorphisms in apolipoprotein E. Cerebrovascular amyloidosis is now being studied in a variety of in vitro and in vivo models, including cultured vascular smooth muscle cells, transgenic mice, and aged animals such as nonhuman primates. Methods for delivering agents selectively to vascular amyloid in living subjects are now being developed, and these techniques are paving the way to the development of diagnostic tools and therapies for cerebrovascular amyloidosis.

**Key words**: Alzheimer's disease, β-amyloid, Cerebral amyloid angiopathy, Transgenic mice, Primate, Cystatin C, Stroke

#### Introduction

In cerebrovascular amyloidosis (CVA), amyloid is deposited in the walls of cerebral and meningeal blood vessels. Because it renders the vascular wall more susceptible to rupture, CVA increases the risk of intracerebral bleeding, and may be responsible for 15-20% of hemorrhagic stroke in the elderly (Vinters, 1987; Kase, 1994). CVA may also promote intracerebral hemorrhage in patients treated with thrombolytic agents, such as recombinant tissue type plasminogen activator

(Sloan et al., 1995). Although several different proteins can form the definitive B-pleated sheets of amyloid in the brain vasculature, the most common type of cerebrovascular amyloid derives from the B-amyloid peptide (AB), which also forms the cores of senile plaques in Alzheimer's disease (Wong et al., 1985; Van Duinen et al., 1987; Castaño and Frangione, 1988; Joachim et al., 1988; Prelli et al., 1988a). AB is a peptide of 39-43 amino acids that is derived from the B-amyloid precursor protein (BPP; Haass and Selkoe, 1993; Schenk et al., 1995). The form of AB in vascular B-amyloid differs somewhat from that in the brain parenchyma (Prelli et al., 1988a,b; Roher et al., 1993; Castaño et al., 1996), and also may be younger than plaque amyloid in the Alzheimer brain (Roher et al., 1993). There is evidence that vascular abnormalities may contribute to the genesis of senile plaques (Miyakawa et al., 1974, 1982; Glenner, 1979), a hypothesis that remains controversial (Kawai et al., 1990, 1992). While various conditions can promote CVA (Vinters, 1992), the most prominent risk factors for the disorder are increasing age (Tomonaga, 1981; Vinters and Gilbert, 1983; Esiri and Wilcock, 1986), Alzheimer's disease (Mandybur, 1975; Esiri and Wilcock, 1986; Yamada et al., 1987; Vinters, 1992; Ellis et al., 1996; Premkumar et al., 1996), and genetic influences (Ghiso et al., 1986; Luyendijk et al., 1986; Castaño and Frangione, 1988; Levy et al., 1989, 1990; Van Broeckhoven et al., 1990; Haan et al., 1991; Hendriks et al., 1992; Graffagnino et al., 1995; Greenberg et al., 1995; Petersen et al., 1995; Wattendorff et al., 1995; Bornebroek et al., 1996; Ólafsson et al., 1996; Premkumar et al., 1996; Vidal et al., 1996; Warzok et al., 1998). In Alzheimer's disease, there is a relationship between CVA and the degree of cerebral arteriosclerosis (Ellis et al., 1996).

#### Genetic influences on CVA

Genetics present a fortuitous window on the pathobiology of CVA. Older persons with one or two apolipoprotein E- $\varepsilon$ 4 alleles, in addition to being predisposed to Alzheimer's disease, tend also to have a greater vascular  $\beta$ -amyloid load (Greenberg et al., 1995;

Offprint requests to: Lary C. Walker, Neuroscience Therapeutics, Parke-Davis Pharmaceutical Research Division, Warner-Lambert, 2800 Plymouth Road, Ann Arbor, MI 48105, USA. Fax: 734-622-7178. e mail: lary.walker@wl.com

Premkumar et al., 1996; Warzok et al., 1998). Aß forms a complex with all three isoforms of apoE; however, in guinea pigs, the A $\beta$ 1-40/apoE4 complex is transported across the BBB and sequestered by brain capillaries, whereas complexes of A $\beta$ 1-40 with apoE2 and apoE3 are not (Martel et al., 1997).

CVA is caused by particular mutations in the genes coding for the precursors of several amyloidogenic proteins. Hereditary cerebral hemorrhage with amyloidosis, Dutch type (HCHWA-D) arises from a missense point mutation at codon 693 (amino acid 22 within the AB region) of BPP (Levy et al., 1990; Haan et al., 1991; Hendriks et al., 1992; Bornebroek et al., 1996). The substitution of adenine for guanine at the "Dutch" locus recently has been found in Italian families with CVA and hemorrhagic stroke (Bugiani et al., 1998). Since the Dutch cases have a cytosine for guanine substitution at the same locus, it appears that the site, rather than the type, of mutation is key to the development of CVA. The Icelandic form of hereditary cerebral hemorrhage (HCHWA-I, or hereditary cystatin C amyloid angiopathy) is caused by a point mutation in the cystatin C gene (Ghiso et al., 1986; Castaño and Frangione, 1988; Levy et al., 1989; Graffagnino et al., 1995; Olafsson et al., 1996), and meningocerebrovascular deposition of transthyretin-based amyloid results from a point mutation in the transthyretin gene (Petersen et al., 1995; Vidal et al., 1996). Although Icelandic cerebrovascular amyloid does not include AB, some B-amyloid deposits in both HCHWA-D and Alzheimer's disease contain non-mutant cystatin C (Maruyama et al., 1990; Vinters et al., 1990). The presence of Icelandic cerebrovascular amyloidosis is associated with abnormally low levels of cystatin C in the cerebrospinal fluid (Löfberg et al., 1987; Shimode et al., 1991), possibly because the molecule is sequestered by the amyloidotic vessels (Löfberg et al., 1987). In Alzheimer patients AB levels in the cerebrospinal fluid also are reduced in the presence of abundant CVA (Pirttila et al., 1996).

It is not yet certain how the amino acid substitution at position 22 within AB results in the vascular accumulation of amyloid in HCHWA-D. The predominant form of AB in the vasculature of Dutch cases is AB1-40 and its carboxy-terminal truncated derivatives (Castaño et al., 1996), confirming a strong relationship between CVA and AB1-40 levels in tissue (Suzuki et al., 1994). In vitro, AB with the Dutch mutation more readily self-aggregates into fibrils (Wisniewski et al., 1991) of greater stability (Fraser et al., 1992) than does wild-type AB. Significantly, in vitro studies also indicate that the Dutch mutation augments the toxicity of AB1-40 toward cultured smooth muscle cells (Davis and Van Nostrand, 1996). A link between Aß aggregation and the toxicity of the peptide to vascular smooth muscle cells has recently been established. Blockade of aggregation via pretreatment with Congo Red prevents the smooth muscle cellular degeneration associated with exposure to the Dutch variant of AB40 in vitro (Van Nostrand et al., 1998), suggesting that the assembly of amyloid aggregates on smooth muscle cells represents a key step in the pathogenesis of HCHWA-D. The fibrillar amyloid likely triggers a cascade of immune/inflammatory events that ultimately results in the characteristic loss of smooth muscle cells following amyloid deposition (Fig. 3).

Recently, CVA has been linked to two rare, familial forms of Alzheimer's disease involving mutations in

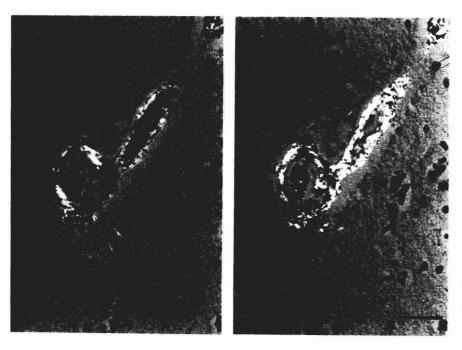

Fig. 1. Congophilic blood vessel in the neocortex of a person who had died of Alzheimer's disease. A and B show the same vessel under crossed polarizing filters; note the shift in birefringence when one polarizer is rotated slightly (arrows). Bar: 50  $\mu$ m.



presenilin genes. In a Volga German family, a mutation in presenilin-2 causes dementia with considerable CVA and relatively few senile plaques and neurofibrillary tangles (Nochlin et al., 1998). An unusual Finnish variant of Alzheimer's disease with deletion of exon 9 of presenilin-1 is characterized by spastic paraparesis followed by dementia, and a pathological signature of very large, diffuse-type B-amyloid plaques, neurofibrillary tangles and CVA (Crook et al., 1998). Thus, certain mutations in the presenilins can be added to the list of genetic causative or risk factors for CVA.

### Anatomical and histological distribution of CVA

Amyloidotic cerebral blood vessels usually are located in the neocortex and adjacent leptomeninges; they are less common in the hippocampus, rare in the cerebellum and basal ganglia, and occur seldom, if ever, in the diencephalon and lower brainstem. Vessels in the white matter are infrequently involved. Arterioles are the most commonly affected vessel type, but amyloidotic venules and capillaries are sometimes seen (Mandybur, 1975). In any particular patient, CVA can be found in any lobe of the brain, and when vascular amyloid is abundant, more than one region is usually involved (Kase, 1994).

Cerebrovascular amyloidosis also is termed cerebral amyloid angiopathy or, because it frequently stains

**Fig. 2. A.** Immunostained  $\beta$ -amyloid (arrow) in the *tunica media* of an arteriole in the neocortex of an aged (56-year old) Chimpanzee (*Pan troglodytes*) Bar: 25  $\mu$ m. **B.** Electron microscopic image of  $\beta$ -amyloid fibrils in the basal lamina (*tunica media*) of the aged chimpanzee. Bar: 100 nm.

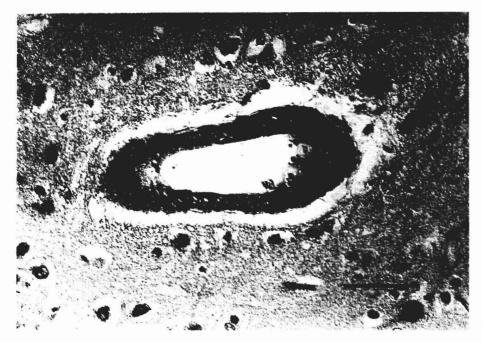

Fig. 3. Hematoxylin and eosin- (H&E) stained amyloidotic cortical arteriole in a case of Alzheimer's disease. The amyloid depositis are eosinophilic and smooth muscle cells are sparse, giving the vascular wall a hyaline appearance. Bar: 50  $\mu$ m.

strongly with Congo Red (Fig. 1), congophilic angiopathy. CVA occurs primarily in the tunica media and tunica adventitia of arterioles. Within the vascular wall, the basal lamina appears to be a primary site of deposition (Miyakawa et al., 1974; Yamada et al., 1987; Perlmutter and Chui, 1990; Fig. 2); other components of the vessel are sometimes affected in CVA, such as the smooth muscle cells (Coria et al., 1989; Kawai et al., 1993; Wisniewski et al., 1994). Radiolabeled AB1-40 binds selectively to amyloid deposits in the tunica media of sectioned arterioles in vitro (Maggio et al., 1992). When stained with hematoxylin and eosin, the amyloidotic arteriolar wall appears thickened and eosinophilic, with an amorphous, hyaline appearance; if amyloid is ample, the nuclei of smooth muscle cells within the tunica media are indistinct or absent (Fig. 3). In some cases, vascular amyloid deposits are coextensive with diffuse or plaque-like amyloid in the neuropil (Fig. 4). Ultrastructurally, cerebrovascular amyloid is composed of masses of fibrils of approximately 7-10 nm diameter (Fig. 2B).

In affected vessels, Aß sometimes coexists with BPP (Tagliavini et al., 1990; Uno et al., 1996), and smooth muscle cells are implicated in the pathogenesis of CVA (Kawai et al., 1990; Wisniewski and Wiegel, 1994; Frackowiak et al., 1995; Wisniewski et al., 1995; Davis and Van Nostrand, 1996). The CSF contains soluble Aß (Seubert et al., 1992), which, particularly in subarachnoid vessels, could be one source of vascular amyloid (Ghersi-Egea et al., 1996). However, other sources of Aß must be considered in capillaries and venules of the neuroparenchyma, since these vessels lack smooth muscle cells. The bloodstream, pericytes, and cells within the neural parenchyma are three possibilities. In humans with AD, the levels of soluble AB1-40 in the brain correlate with the severity of CVA (Suzuki et al., 1994).

CVA is sometimes associated with cerebral vasculitis, and activated macrophages coexist with the amyloid deposits in granulomatous angiitis, sporadic CVA, and HCHWA-I (Wisniewski et al., 1996). In Alzheimer's disease, activated microglia colocalize with perivascular AB deposits as well (Uchihara et al., 1997). Nonsteroidal antiinflammatory drugs (NSAIDs) may reduce the risk of Alzheimer's disease (Rogers et al., 1996; Stewart et al., 1997), and have recently been shown to reduce activated microglia in the AD brain (Mackenzie and Munoz, 1998). It will be important to determine whether NSAIDs suppress microglial/pericytic involvement in CVA; animal models of the disorder will be useful for testing this hypothesis.

Given the rather uneven distribution of amyloid deposits within the walls of cerebral vessels, understanding the local factors that permit or promote the seeding and growth of aggregates is a significant issue. Bronfman et al. (1998) have begun to address this problem by demonstrating that laminin inhibits the aggregation of both wild-type AB40 and the Dutch variant of AB40. This process was blocked even when pre-aggregated fibrils were added to the solution, suggesting that laminin blocks the step at which additional fibrils/protofibrils are added to the existing aggregate. Laminin thus may be an important inhibitor of aggregation, especially at the level of the cerebral vessel.

A better understanding of the factors that influence amyloid aggregation in vessels also will have implications for treating CVA in the clinic. The

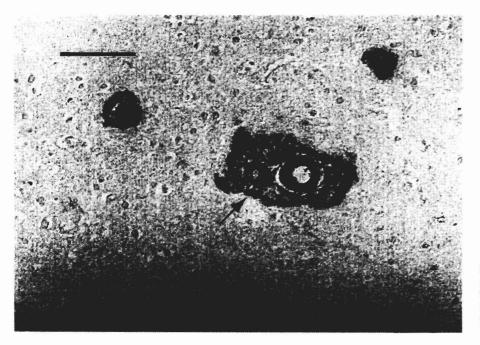

Fig. 4.  $\beta$ -amyloid-immunostained section of neocortex from a case of Alzheimer's disease with profuse CVA. Note the deposition of amyloid in the neural parenchyma surrounding the affected blood vessel. Bar: 100  $\mu$ m.

progression of CVA from mild (asymptomatic) to severe (association with hemorrhage) represents an accumulation of amyloid in affected vessels rather than an increase in the number of vessels affected. Alonzo et al. (1998) studied this progression by evaluating the vasculature in postmortem brain samples. The severity of CVA in these cases was most closely correlated with an increase in the amount of AB40 per vessel, while the proportion of vessels affected remained constant between mild and severe cases. Furthermore, increasing gene dosage of the ApoE4 allele from 0, 1 to 2 copies was associated with increased AB40 load per vessel (Alonzo et al., 1998). Thus the progression from asymptomatic to advanced CVA is a result of the accumulation of amyloid in vessels that have been previously seeded with amyloid, and apolipoprotein E4 somehow promotes this process. The therapeutic implications of these findings are obvious; compounds that can inhibit the accretion of AB onto existing vascular amyloid deposits would be expected to prevent the development of amyloid-associated hemorrhagic stroke.

### Animal models of CVA

A variety of nonhuman species naturally manifest CVA as they age, most notably nonhuman primates and dogs (see Walker, 1997 for review). While a small amount of immunoreactive vascular AB can be found in the brains of some BPP-transgenic mice (Fig. 5), it is not plentiful in most mouse models; however, one transgenic mouse expressing human BPP751 via a Thy-1 promoter (Sturchler-Pierrat et al., 1997) does develop significant CVA (Jucker et al., 1998). Full-length human BPP with the Dutch mutation has been expressed in at least one line of transgenic mice, with no apparent cerebral  $\beta$ amyloidosis in hemizygous animals up to 11 months of age (Greenberg et al., 1996). Furthermore, mice transgenic for the C-terminal 99 amino acids of human  $\beta$ PP have high blood levels of A $\beta$ , yet they do not develop cerebral amyloidosis up to the age of 29 months (Fukuchi et al., 1996). Elevated circulating A $\beta$  alone thus is not sufficient to induce CVA or senile plaques, at least in rodents. In aged nonhuman primates, however, cerebral  $\beta$ -amyloid can be labeled by circulating, synthetic A $\beta$  (below).

Cerebrovascular *B*-amyloidosis is a common finding with age in many species of nonhuman primates, from prosimians to great apes (Walker, 1997) Some primate species are particularly prone to CVA, for example squirrel monkeys (Walker et al., 1990). In monkeys, CVA most frequently afflicts the neocortex. The globus pallidus, diencephalon, lower brainstem and cerebellum are unaffected. Between these two extremes lie a number of areas with varying degrees of CVA, including the amygdala, hippocampus, and the anterior neostriatum (the nucleus accumbens, in particular, sometimes has prominent vascular amyloid in monkeys; the caudate nucleus and putamen do not). Just as the extent of CVA varies among animals, so does the pattern of vascular involvement in susceptible regions. Within the neocortex as a whole, CVA often ranges from areas with severe CVA to areas with none at all. For example, both CVA and parenchymal amyloid are rare in the occipital lobe of rhesus monkeys, and relatively abundant in the anterior frontal and temporal lobes. The paucity of CVA in the occipital lobe of monkeys differs from AD cases with CVA and HCHWA-D cases, in which the occipital



Fig. 5. Immunoreactive  $\beta$ -amyloid (arrow) in the wall of a cortical blood vessel from a mouse transgenic for human APP (APP695. K670N-M671L; Tg 2576 (Hsiao et al., 1996). CVA is rare in this transgenic model of cerebral  $\beta$ -amyloidosis. Note that the immunoreactivity appears to be within delimited structures, possibly cellular processes. Note also the parenchymal amyloid deposits in the region. Bar: 50  $\mu$ m.

lobe can be substantially involved (Tomonaga, 1981; Wong et al., 1985; Vinters, 1987; Wattendorff et al., 1995).

Human vascular β-amyloid has relatively less of the longer, 42-amino acid form of the peptide than the shorter forms (Prelli et al., 1988a,b; Roher et al., 1993). In rhesus monkeys, arteriolar amyloid was labeled similarly with antibodies specific to the AB40 and AB42 carboxy-terminals, but many small cortical vessels were positive only for AB42 (Gearing et al., 1996). A similar finding has been reported in cynomolgus monkeys (Macaca fascicularis) (Nakamura et al., 1995), and preliminary observations indicate a preponderance of AB42 also in squirrel monkey capillaries, suggesting that capillaries and arterioles may contain different ratios of the C-terminal AB40 and AB42 molecules (see below). We should note in this regard that enzyme-linked immunosorbent assays (ELISA) indicate that immunohistochemistry-based quantitation may underestimate the levels of AB42 in primate brain (Sawamura et al., 1997).

#### The squirrel monkey model of CVA

Squirrel monkeys (Saimiri sciureus) are small, New World monkeys that usually develop some degree of CVA by the age of about 15 years (Walker et al., 1990; Walker, 1993). Capillaries are more frequently affected in Saimiri than in rhesus monkeys and humans (Fig. 6). Aß immunohistochemistry is the most sensitive method for detecting CVA in squirrel monkeys; conventional Thioflavin stains are somewhat less sensitive, and Congo Red birefringence marks only a small fraction of the vessels seen using immunohistochemistry. Capillaries in particular are seldom birefringent with Congo Red when viewed with cross-polarized light, and amyloid fibrils in small vessels are difficult to detect by electron microscopy. Amyloid in large vessels is immunoreactive with C-terminal antibodies to both AB40 and AB42 in *Saimiri*, but capillaries contain mainly AB42, (Walker, 1997) the form that predominates in diffuse parenchymal plaques. Capillary AB in squirrel monkeys thus may be soluble, or prefibrillar, in nature.

The preferential deposition of amyloid in the vasculature of squirrel monkeys might have a genetic basis. Our initial studies (Levy et al., 1995) found no evidence for a mutation either at codon 692 (Hendriks et al., 1992) or codon 693 (Levy et al., 1990) of BPP, and apoE in squirrel monkeys is essentially the same as that in other nonhuman primates (Gearing et al., 1994; Mufson et al., 1994; Poduri et al., 1994; Weisgraber et al., 1994; Calenda et al., 1995; Morelli et al., 1996). Because the amyloidogenic protein comprising CVA in squirrel monkeys is primarily Aß, we were surprised to discover that these animals have a missense mutation in cystatin C at the Icelandic locus (Wei et al., 1996). An Icelandic-like mutation also has been implicated in a case of sporadic CVA in which both Aß and cystatin C were deposited in the vascular walls (Graffagnino et al., 1995). Thus there may be link, as yet unexplained, between these two amyloidogenic proteins in some cases of human CVA. Mice transgenic for mutant human cystatin C might furnish clues to the role of this protein in both HCHWA-I and ABCVA.

# Experimental analysis of cerebrovascular amyloidosis *in vitro* and *in vivo*

#### In vitro studies

A number of elegant studies have been conducted



Fig. 6. Amyloidotic cortical capillary from an aged (14 years) squirrel monkey (Saimiri sciureus). Note the amyloid «bloom» extending from the vessel into the adjacent neuropil (arrow). Bar: 50  $\mu$ m. using *in vitro* models of CVA, usually in cells or tissues from dogs. Canine amyloid deposits generally occur in the intercellular spaces of the arteriolar tunica media, similar to deposits in humans (Pauli and Luginbühl, 1971; Yamaguchi et al., 1992) and nonhuman primates (Cork and Walker, 1993; Uno et al., 1996), and supporting the hypothesized role of vascular smooth muscle cells in the production of arteriolar CVA (Kawai et al., 1995; Davis and Van Nostrand, 1996). Wisniewski et al. (1995) analyzed Aß production in cultured smooth

(Cork and Walker, 1993; Uno et al., 1996), and supporting the hypothesized role of vascular smooth muscle cells in the production of arteriolar CVA (Kawai et al., 1993; Wisniewski and Wiegel, 1994; Frackowiak et al., 1995; Davis and Van Nostrand, 1996). Wisniewski et al. (1995) analyzed Aß production in cultured smooth muscle cells, fibroblasts and endothelial cells from cerebral and peripheral blood vessels of young and aged dogs. Only myocytes from aged animals accumulated intracellular AB, and in some myocytes, electron microscopy showed that at least some of the AB was in fibrillar form. In living, organotypic cultures of leptomeninges and blood vessels from aged dogs, Prior et al. (1995) studied the binding of exogenous, fluoresceinlabeled AB1-40 to endogenous vascular amyloid. These researchers found that physiological concentrations of exogenous Aß selectively bind to existing, extracellular deposits, and thereby contribute to the progression of CVA. In addition, the viability of cells in the vascular wall is diminished in many areas of B-amyloid deposition, possibly predisposing the vessels to rupture (Prior et al., 1996).

The pathophysiological effects of beta-amyloid have been investigated using bovine middle cerebral arteries. Aß-induced endothelial damage was evidenced by increased vasoconstriction and reduced responsiveness to endothelium-dependent vasodilatory substances, i.e. acetylcholine and bradykinin (Price et al., 1997; Suo et al., 1997; Sutton et al., 1997; Thomas et al., 1997). Reactive oxygen species were implicated in the Aßinduced cytotoxicity, since co-administration of SOD blocked the AB-induced increase in vasoconstriction. These findings suggest that alterations in vascular tone are the result of damage to the endothelial cells that is mediated by reactive oxygen species. More recently, an additional report has concluded that AB can increase vessel tone in an endothelium-independent fashion. AB-induced cytotoxicity, AB-induced Unlike vasoactivity is immediate, occurs in response to low doses of freshly solubilized peptide, and appears to be inversely related to the amyloidogenic potential of the Aß peptides (Crawford et al., 1998). These effects were obtained in vessels lacking the endothelial layer. The investigators therefore concluded that the mechanism of AB-vasoactivity is distinct from that of AB-cytotoxicity. Although free radicals appear to modulate the vasoactive effects, the lack of requirement for endothelium suggests that the loss of the free radical balance (between NO and  $O^{2-}$ ) may be a secondary influence on AB enhancement of vasoconstriction. Although the mechanism of augmented vascular tone is not yet apparent, one could imagine a scenario in which elevated levels of AB induce a state of chronic, subclinical ischemia that could have long-term consequences for the pathogenesis of both

#### CVA and Alzheimer's disease.

# The transendothelial transport of AB in nonhuman primates

There is a growing list of receptors that are capable of binding and/or transporting free AB as well as AB complexed to apolipoproteins J and E, including the receptor for advanced glycation end products (RAGE), gp330/megalin, scavenger receptor, and lipoprotein receptors (Martel et al., 1996; Zlokovic, 1996; Zlokovic et al., 1996; Poduslo et al., 1997). Circulating AB can be transported across the blood-brain barrier by a specific mechanism (Zlokovic et al., 1993; Maness et al., 1994; Poduslo et al., 1997). The permeability of the BBB to an AB/ApoJ complex is among the highest yet determined for a peptide or protein (Zlokovic et al., 1996). Furthermore, infusion of radiolabeled AB into the bloodstream of aged monkeys results in selective labeling of existing cerebrovascular amyloid deposits (Ghilardi et al., 1996; Mackic et al., 1998). The delivery of AB1-40 to brain can be enhanced also by conjugating the peptide to a monoclonal antibody directed against the human insulin receptor (Wu et al., 1997). In contrast to other studies, Wu et al. (1997) found no evidence of transendothelial transport of circulating AB (not complexed to the insulin antibody) in normal adult rhesus monkeys. However, several factors, alone or in combination, could enhance the BBB transport and brain sequestration of AB in aged monkeys. For example, there may be augmented binding of AB to endogenous ligands for specific BBB transport systems (Zlokovic, 1996), reduced systemic clearance of the peptide, reduced peripheral and central metabolism, and greater concentration and retention of AB by preexisting amyloid deposits (Mackic et al., 1998). Furthermore, species prone to developing CVA might have more vigorous (or more numerous) BBB transport systems for AB (Zlokovic et al., 1997). In any case, it is now clear that amyloid deposits in cerebral blood vessels can be labeled by ligands delivered through the bloodstream. The bulk of the data also indicate that naturally occurring AB in the bloodstream is one potential source of amyloid deposits in the senescent cerebral vasculature. Aged squirrel monkeys and dogs are presently the best available animal models for studying CVA in vivo, but we expect that transgenic mouse models of the disorder will soon become available to the research community as well.

#### Seeding of CVA in vivo

Finally, it is worth mentioning that studies with nonhuman primates suggest that CVA and senile plaques can be induced by intracerebral injection of Alzheimeric brain tissue.  $\beta$ -amyloid-containing human brain homogenates were injected into the brains of young marmosets (~2 years old), and the brains were analyzed 6-7 years later (Baker et al., 1993). CVA and senile plaques were found in several of the experimental animals, but not in age-matched controls. The results suggest that, like prion diseases (Prusiner, 1995), ßamyloid deposits in the neuroparenchyma and blood vessels can be induced by exogenously administrated material. Although infusions of purified AB1-40 into the primate brain have not produced plaques or CVA (Kowall et al., 1992; Podlisny et al., 1992), the elapsed time between infusion and sacrifice was only weeks to months, possibly too short for mature amyloid deposits to develop. In addition, the aged brain might be more vulnerable to exogenously administered amyloid (Yankner et al., 1998). Furthermore, AB1-42 should promote in vivo fibrillization more effectively than does AB1-40, and the inclusion of cofactors or "chaperones" for AB also might facilitate deposition (Afagh et al., 1996). The growing list of in vitro and animal models should accelerate hypothesis-testing on the cause, diagnosis and treatment of CVA in humans.

Acknowledgments. We gratefully acknowledge Dr. Margaret L. Walker for essential support in the development and preparation of this manuscript. Portions of the research were underwritten by grants from the U.S. Public Health Service (NS20471 and AG05146) and from the Deutsche Forschungsgemeinschaft (Ke 599/1-1).

#### References

- Afagh A., Cummings B.J., Cribbs D.H., Cotman C.W. and Tenner A.J. (1996). Localization and cell association of C1q in Alzheimer's disease brain. Exp. Neurol. 138, 22-32.
- Alonzo N.C., Human B.T., Rebeck G.W. and Greenberg S.M. (1998). Progression of cerebral amyloid angiopathy: accumulation of amyloid-beta40 in affected vessels. J. Neuropathol. Exp. Neurol. 57, 353-359.
- Baker H.F., Ridley R.M., Duchen L.W., Crow T.J. and Bruton C.J. (1993). Evidence for the experimental transmission of cerebral βamyloidosis to primates. Int. J. Exp. Pathol. 74, 441-454.
- Bornebroek M., Haan J., Maat-Schieman M.L.C., Van Duinen S.G. and Roos R.A.C. (1996). Hereditary cerebral hemorrhage with amyloidosis-Dutch type (HCHWA-D): I- a review of clinical, radiologic and genetic aspects. Brain Pathol. 6, 111-114.
- Bronfman F.C., Alvarez A., Morgan C. and Inestrosa N.C. (1998). Laminin blocks the assembly of wild-type A beta and the Dutch variant peptide into Alzheimer's fibrils. Amyloid 5, 16-23.
- Bugiani O., Padovani A., Magoni M., Andora G., Sgarzi M., Savoiardo M., Bizzi A., Giaccone G., Rossi G. and Tagliavini F. (1998). An Italian type of HCHWA. Neurobiol. Aging 19, S238.
- Calenda A., Jallegeas V., Silhol S., Bellis M. and Bons N. (1995). Identification of a unique apolipoprotein E allele in Microcebus murinus; apoe brain distribution and co-localization with β-amyloid and tau proteins. Neurobiol. Dis. 2, 169-176.
- Castaño E.M. and Frangione B. (1988). Biology of disease. Human amyloidosis, Alzheimer disease and related disorders. Lab. Invest. 58, 122-132.
- Castaño E.M., Prelli F., Soto C., Beavis R., Matsubara E., Shoji M. and Frangione B. (1996). The length of amyloid-ß in hereditary cerebral hemorrhage with amyloidosis, Dutch type. J. Biol. Chem. 271, 32185-32191.

- Coria F., Larrondo-Lillo M. and Frangione B. (1989). Degeneration of smooth muscle cells in beta-amyloid angiopathies. J. Neuropathol. Exp. Neurol. 48, 368.
- Cork L.C. and Walker L.C. (1993). Age-related lesions, nervous system. In: Nonhuman primates II. Jones T.C., Mohr U. and Hunt R.D. (eds). Springer-Verlag. New York. pp 173-183.
- Crawford F., Suo Z., Frang C. and Mullan M. (1998). Characteristics of the *in vitro* vasoactivity of beta-amyloid peptides. Exp. Neurol. 150, 159-168.
- Crook R., Verkkoniemi A., Perez-Tur J., Mehta N., Baker M., Houlden H., Farrer M., Hutton M., Lincoln S., Hardy J., Gwinn K., Somer M., Paetau A., Kalimo H., Ylikoski R., Poyhonen M., Kucera S. and Haltia M. (1998). A variant of Alzheimer's disease with spastic paraparesis and unusual plaques due to deletion of exon 9 of presenilin 1. Nat. Med. 4, 452-455.
- Davis J. and Van Nostrand W.E. (1996). Enhanced pathologic properties of Dutch-type mutant amyloid β-protein. Cell Biol. 93, 2996-3000.
- Ellis R.J., Olichney J.M., Thal L.J., Mirra S.S., Morris J.C., Beekly D. and Heyman A. (1996). Cerebral amyloid angiopathy in the brains of patients with Alzheimer's disease: The CERAD experience, part XV. Neurology 46, 1592-1596.
- Esiri M.M. and Wilcock G.K. (1986). Cerebral amyloid angiopathy in dementia and old age. J. Neurol. Neurosurg. Psychiat. 49, 1221-1226.
- Frackowiak J., Mazur-Kolecka B., Wisniewski H.M., Potempska A., Carroll R.T., Emmerling M.R. and Kim K.S. (1995). Secretion and accumulation of Alzheimer's β-protein by cultured vascular smooth muscle cells from old and young dogs. Brain Res. 676, 225-230.
- Fraser P.E., Nguyen J.T., Inouye H., Surewicz W.K., Selkoe D.J., Podlisny M. and Kirschner D.A. (1992). Fibril formation by primate, rodent, and Dutch- hemorrhagic analogues of Alzheimer amyloid βprotein. Biochemistry 31, 10716-10723.
- Fukuchi K., Ho L., Younkin S.G., Kunkel D.D., Ogburn C.E., Deeb S.S., Nochlin D., Wegiel J., Wisniewski H.M. and Martin G.M. (1996). High levels of circulating β-amyloid peptide do not cause cerebral βamyloidosis in transgenic mice. Am. J. Pathol. 149, 219-227.
- Gearing M., Rebeck G.W., Hyman B.T., Tigges J. and Mirra S.S. (1994). Neuropathology and apolipoprotein E profile of aged chimpanzees: implications for Alzheimer disease. Proc. Natl. Acad. Sci. USA 91, 9382-9286.
- Gearing M., Tigges J., Mori H. and Mirra S.S. (1996). Aβ<sub>40</sub> is a major form of β-amyloid in nonhuman primates. Neurobiol. Aging 17, 903-908.
- Geula C., Wu C.K., Saroff D., Lorenzo A., Yuan M. and Yankner B.A. (1998). Aging renders the brain vulnerable to amyloid beta-protein neurotoxicity. Nat. Med. 4, 827-831.
- Ghersi-Egea J.-F., Gorevic P.D., Ghiso J., Frangione B., Patlak C.S. and Fenstermacher J.D. (1996). Fate of cerebrospinal fluid-borne amyloid β-peptide: Rapid clearance into blood and appreciable accumulation by cerebral arteries. J. Neurochem. 67, 880-883.
- Ghilardi J.R., Catton M., Stimson E.R., Rogers S., Walker L.C., Maggio J.E. and Mantyh P.W. (1996). Intra-arterial infusion of [<sup>125</sup>]AB1-40 labels amyloid deposits in the aged primate brain *in vivo*. Neuroreport 7, 2607-2611.
- Ghiso J., Jensson O. and Frangione B. (1986). Amyloid fibrils in hereditary cerebral hemorrhage with amyloidosis of Icelandic type is a variant of γ-trace basic protein (cystatin C). Proc. Natl. Acad. Sci. 83, 2974-2978.

- Glenner G.G. (1979). Congophilic microangiopathy in the pathogenesis of Alzheimer's syndrome (presenile dementia). Med. Hypotheses 5, 1231-1236.
- Graffagnino C., Herbstreith M.H., Schmechel D.E., Levy E., Roses A.D. and Alberts M.J. (1995). Cystatin C mutation in an elderly man with sporadic amyloid angiopathy and intracerebral hemorrhage. Stroke 26, 2190-2193.
- Greenberg B.D., Savage M.J., Howland D.S., Ali S.M., Siedlak S.L., Perry G., Siman R. and Scott R.W. (1996). APP transgenesis: approaches toward the development of animal models for Alzheimer disease neuropathology. Neurobiol. Aging 17, 153-172.
- Greenberg S.M., Rebeck G.W., Vonsattel J.-P.G., Gomez-Isla T. and Hyman B.T. (1995). Apolipoprotein Eε 4 and cerebral hemorrhage associated with amyloid angiopathy. Ann. Neurol. 38, 254-259.
- Haan J., Hardy J.A. and Roos R.A.C. (1991). Hereditary cerebral hemorrhage with amyloidosis - Dutch type: its importance for Alzheimer research. Trends Neurosci. 14, 231-234.
- Haass C. and Selkoe D.J. (1993). Cellular processing of β-amyloid precursor protein and the genesis of amyloid β-peptide. Cell 75, 1039-1042.
- Hendriks L., van Duijn C.M., Cras P., Cruts M., Van Hul W., van Harskamp F., Warren A., McInnis M.G., Antonarakis S.E., Martin J-J., Hofman A. and Van Broeckhoven C. (1992). Presenile dementia and cerebral haemorrhage linked to a mutation at codon 692 of the β-amyloid precursor protein gene. Nature Genet. 1, 218-221.
- Hsiao K., Chapman P., Nilsen S., Eckman C., Harigaya Y., Younkin S., Yang F. and Cole G. (1996). Correlative memory deficits, Aß elevation, and amyloid plaques in transgenic mice. Science 274, 99-102.
- Joachim C.L., Duffy L.K., Morris J.H. and Selkoe D.J. (1988). Protein chemical and immunocytochemical studies of meningovascular βamyloid protein in Alzheimer's disease and normal aging. Brain Res. 474, 100-111.
- Jucker M., Stalder M., Tolnay M., Wiederhold K.H., Abramowski D., Sommer B., Staufenbiel M. and Calhoun M.E. (1998). Cerebral amyloid angiopathy occurs in conjunction with amyloid plaque formation in APP transgenic mice. Neurobiol. Aging 19, S276-S277.
- Kase C.S. (1994). Cerebral amyloid angiopathy. Intracerebral hemorrhage. Kase C.S. and Caplan L.R. (eds). Butterworth-Heinemann. Boston. pp 179-200.
- Kawai M., Cras P. and Perry G. (1992). Serial reconstruction of betaprotein amyloid plaques: relationship to microvessels and size distribution. Brain Res. 592, 278-282.
- Kawai M., Cras P., Siedlak S., Lowery D., Gonzales-DeWhitt P., Greenberg B., Shelton E., Gambetti P. and Perry G. (1990). Role of vascular smooth muscle cells in amyloid deposition in cerebral amyloid angiopathy. J. Neuropathol. Exp. Neurol. 49, 331.
- Kawai M., Kalaria R.N., Harik S.I. and Perry G. (1990). The relationship of amyloid plaques to cerebral capillaries in Alzheimer's disease. Am. J. Pathol. 137, 1435-1446.
- Kawai M., Kalaria R.N., Cras P., Siedlak S.L., Velasco M.E., Shelton E.R., Chan H.W., Greenberg B.D. and Perry G. (1993). Degeneration of vascular muscle cells in cerebral amyloid angiopathy of Alzheimer disease. Brain Res. 623, 142-146.
- Kowall N.W., McKee A.C., Yankner B.A. and Beal M.F. (1992). In vivo neurotoxicity of beta-amyloid [β(1-40)] and the β(25-35) fragment. Neurobiol. Aging 13, 537-542.
- Levy E., Amorim A., Frangione B. and Walker L.C. (1995). ß-amyloid precursor protein gene in squirrel monkeys with cerebral amyloid

angiopathy. Neurobiol. Aging 16, 805-808.

- Levy E., Carman M.D., Fernández-Madrid I.J., Power M.D., Lieberburg I., van Duinen S.G., Bots G.T.A.M., Luyendijk W. and Frangione B. (1990). Mutation of the Alzheimer's disease amyloid gene in hereditary cerebral hemorrhage, Dutch type. Science 248, 1124-1126.
- Levy E., Lopez-Otin C., Ghiso J., Geltner D. and Frangione B. (1989). Stroke in Icelandic patients with hereditary amyloid angiopathy is related to a mutation in the cystatin C gene, an inhibitor of cysteine proteases. J. Exp. Med. 169, 1771-1778.
- Löfberg H., Grubb A.O., Nilsson E.K., Jensson O., Budmundsson G., Blöndal H., Arnason A. and Thorsteinsson L. (1987). Immunohistochemical characterization of the amyloid deposits and quantitation of pertinent cerebrospinal fluid proteins in hereditary cerebral hemorrhage with amyloidosis. Stroke 18, 431-440.
- Luyendijk W., Vegter-van der Vlis M. and Went L.N. (1986). Epidemiological and clinical aspects of hereditary cerebral hemorrhage in Dutch families. Acta Neurol. Scand. 73, 313.
- Mackenzie I.R. and Munoz D.G. (1998). Nonsteroidal anti-inflammatory drug use and Alzheimer-type pathology in aging. Neurology 50, 986-990.
- Mackic J.B., Weiss M.H., Miao W., Kirkman E., Ghiso J., Calero M., Bading J., Frangione B. and Zlokovic B.V. (1998). Cerebrovascular accumulation and increased blood-brain barrier permeability to circulating Alzheimer's amyloid ß peptide in aged squirrel monkey with cerebral amyloid angiopathy. J. Neurochem. 70, 210-215.
- Maggio J.E., Stimson E.R., Ghilardi J.R., Allen C.J., Dahl C.E., Whitcomb D.C., Vigna S.R., Vinters H.V., Labenski M.E. and Mantyh P.W. (1992). Reversible *in vitro* growth of Alzheimer disease βamyloid plaques by deposition of labeled amyloid peptide. Proc. Natl. Acad. Sci. USA 89, 5462-5466.
- Mandybur T.I. (1975). The incidence of cerebral amyloid angiopathy in Alzheimer's disease. Neurology 25, 120-126.
- Maness L.M., Banks W.A., Podlisny M.B., Selkoe D.J. and Kastin A.J. (1994). Passage of human amyloid β-protein 1-40 across the murine blood-brain barrier. Life Sci. 55, 1643-1650.
- Martel C.L., Mackic J.B., Matsubara E., Governale S., Miguel C., Miao W., McComb J.G., Frangione B., Ghiso J. and Zlokovic B.V. (1997). Isoform-specific effects of apolipoproteins E2, E3, and E4 on cerebral capillary sequestration and blood-brain barrier transport of circulating Alzheimer's amyloid ß. J. Neurochem. 69, 1995-2004.
- Martel C.L., Mackic J.B., McComb J.G., Ghiso J. and Zlokovic B.V. (1996). Blood-brain barrier uptake of the 40 and 42 amino acid sequences of circulating Alzheimer's amyloid β in guinea pigs. Neurosci. Lett. 206, 157-160.
- Maruyama K., Ikeda S.I.T., Allsop D. and Yanagisawa N. (1990). Immunohistochemical characterization of cerebrovascular amyloid in 46 autopsied cases using antibodies to β protein and cystatin C. Stroke 21, 397-403.
- Miyakawa T., Shimoji A., Kuramoto R. and Higuchi Y. (1982). The relationship between senile plaques and cerebral blood vessels in Alzheimer's disease and senile dementia. Virchows Arch. 40, 121-129.
- Miyakawa T., Sumiyoshi S., Murayama E. and Deshimaru M. (1974). Ultrastructure of capillary plaque-like degeneration in senile dementia. Acta Neuropathol. 29, 229-236.
- Morelli L., Wei L., Amorim A., McDermid J., Abee C.R., Frangione B., Walker L.C. and Levy E. (1996). Cerebrovascular amyloidosis in squirrel monkeys and rhesus monkeys: apolipoprotein E genotype.

FEBS Lett. 379, 132-134.

- Mufson E.J., Benzing W.C., Cole G.M., Wang H., Emerich D.F., Sladek J.R., Morrison J.H. and Kordower J.H. (1994). Apolipoprotein Eimmunoreactivity in aged rhesus monkey cortex: Colocalization with amyloid plaques. Neurobiol. Aging 15, 621-627.
- Nakamura S., Tamaoka A., Sawamura N., Shoji S., Nakayama H., Ono F., Sakakibara I., Yoshikawa Y., Mori H., Goto N. and Doi K. (1995). Carboxyl end-specific monoclonal antibodies to amyloid ß protein (Aß) subtypes (AB42-43) differentiate Aß in senile plaques and amyloid angiopathy in brains of aged cynomolgus monkeys. Neurosci. Lett. 201, 151-154.
- Nochlin D., Bird T.D., Nemens E.J., Ball M.J. and Sumi S.M. (1998). Amyloid angiopathy in a Volga German family with Alzheimer's disease and a presenilin-2 mutation (N1411). Ann. Neurol. 43, 131-135.
- Olafsson Í., Thorsteinsson L. and Jensson Ó. (1996). The molecular pathology of hereditary cystatin C amyloid angiopathy causing brain hemorrhage. Brain Pathol. 6, 121-126.
- Pauli B. and Luginbühl H. (1971). Fluorescenzmikroskopische Untersuchungen der cerebralen Amyloidose bei alten Hunden und senilen Menschen. Acta Neuropathol. 19, 121-128.
- Perlmutter L.S. and Chui H.C. (1990). Microangiopathy, the vascular basement membrane and Alzheimer's disease: A review. Brain Res. Bull. 24, 677-686.
- Petersen R.B., Tresser N.J., Richardson S.L., Gali M., Goren H. and Gambetti P. (1995). A family with oculoleptomeningeal amyloidosis and dementia has a mutation in the transthyretin gene. J. Neuropathol. Exp. Neurol. 54, 8.
- Pirttila T., Mehta P.D., Soininen H., Kim K.S., Heinonen O., Paljärvi L., Kosunen O., Riekkinin P. and Wisniewski H.M. (1996). Cerebrospinal fluid concentrations of soluble amyloid β-protein and apolipoprotein E in patients with Alzheimer's disease. Arch. Neurol. 53, 189-193.
- Podlisny M.B., Stephenson D.T., Frosch M.P., Lieberburg I., Clemens J.A. and Selkoe D.J. (1992). Synthetic amyloid β-protein fails to produce specific neurotoxicity in monkey cerebral cortex. Neurobiol. Aging 13, 561-567.
- Poduri A., Gearing M., Rebeck G.W., Mirra S.S., Tigges J. and Hyman B.T. (1994). Apolipoprotein E4 and beta amyloid in senile plaques and cerebral blood vessels of aged rhesus monkeys. Am. J. Pathol. 144, 1183-1187.
- Poduslo J.F., Curran G.L., Haggard J.J., Biere A.L. and Selkoe D.J. (1997). Permeability and residual plasma volume of human, Dutch variant, and rat amyloid beta-protein 1-40 at the blood-brain barrier. Neurobiol. Dis. 4, 27-34.
- Prelli F., Castaño E., Glenner G.G. and Frangione B. (1988a). Differences between vascular and plaque core amyloid in Alzheimer's disease. J. Neurochem. 51, 648-651.
- Prelli F., Castaño E.M., van Duinen S.G., Bots G.T.A.M., Luyendijk W. and Frangione B. (1988b). Different processing of Alzheimer's βprotein precursor in the vessel wall of patients with hereditary cerebral hemorrhage with amyloidosis-Dutch type. Biochem. Biophys. Res. Commun. 151, 1150-1155.
- Premkumar D.R.D., Cohen D.L., Hedera P., Friedland R.P. and Kalaria R.N. (1996). Apolipoprotein E-ε4 alleles in cerebral amyloid angiopathy and cerebrovascular pathology associated with Alzheimer's disease. Am. J. Pathol. 148, 2083-2095.
- Price J.M., Sutton E.T., Hellermann A. and Thomas T. (1997). Betaamyloid induces cerebrovascular endothelial dysfunction in the rain

brain. Neuro. Res. 19, 534-538.

- Prior R., D'Urso D., Frank R., Prikulis I. and Pavlakovic G. (1995). Experimental deposition of Alzheimer's amyloid β-protein in canine leptomeningeal vessels. Neuroreport 6, 1747-1751.
- Prior R., D'Urso D., Frank R., Prikulis I. and Pavlakovic G. (1996). Loss of vessel wall viability in cerebral amyloid angiopathy. Neuroreport 7, 562-564.

Prusiner S.B. (1995). The prion diseases. Sci. Am. 272, 48-57.

- Rogers J., Webster S., Lue L.F., Brachova L. and Civin W.H. (1996). Inflammation and Alzheimer's disease pathogenesis. Neurobiol. Aging 17, 681-686.
- Roher A.E., Lowenson, J.D., Clarke S., Woods A.S., Cotter R.J., Gowing E. and Ball M.J. (1993). ß-Amyloid (1-42) is a major component of cerebrovascular amyloid deposits: Implications for the pathology of Alzheimer disease. Proc. Natl. Acad. Sci. USA 90, 10836-10840.
- Sawamura N., Tamaoka A., Shoji S., Koo E.H., Walker L.C. and Mori H. (1997). Characterization of amyloid beta protein species in cerebral amyloid angiopathy of a squirrel monkey by immunocytochemistry and enzyme-linked immunosorbent assay. Brain Res. 764, 225-229.
- Schenk D.B., Rydel R.E., May P., Little S., Panetta J., Lieberburg I. and Sinha S. (1995). Therapeutic approaches related to amyloidpeptide and Alzheimer's disease. J. Med. Chem. 38, 4141-4154.
- Seubert P., Vigo-Pelfrey C., Esch F., Lee M., Dovey H., Davis D., Sinha S., Schlossmacher M., Whaley J., Swindlehurst C., McCormach R., Wolfert R., Selkoe D., Lieberburg I. and Schenk D. (1992). Isolation and quantification of soluble Alzheimer's β-peptide from biological fluids. Nature 359, 325-327.
- Shimode K., Fujihara S., Nakamura M., Kobayashi S. and Tsunematsu T. (1991). Diagnosis of cerebral amyloid angiopathy by enzymelinked immunosorbent assay of cystatin C in cerebrospinal fluid. Stroke 22, 860-866.
- Sloan M.A., Price T.R., Petito C.K., Randall A.M.Y., Solomon R.E., Terrin M.L., Gore J., Collen D., Kleiman N., Feit F., Babb J., Herman M., Roberts W.C., Sopko G., Bovill E., Forman S. and Knatterud G.L. (1995). Clinical features and pathogenesis of intracerebral hemorrhage after rt-PA and heparin therapy for acute myocardial infarction: The thrombolysis in myocardial infarction (TIMI) II pilot and randomized clinical trial combined experience. Neurology 45, 649-658.
- Stewart W.F., Kawas C., Corrada M. and Metter E.J. (1997). Risk of Alzheimer's disease and duration of NSAID use. Neurology 48, 626-632.
- Sturchler-Pierrat C., Abramowski D., Duke M., Wiederhold K.-H., Mistl C., Rothacher S., Ledermann B., Bürki K., Frey P., Paganetti P.A., Waridel C., Calhoun M.E., Jucker M., Probst A., Staufenbiel M. and Sommer B. (1997). Two amyloid precursor protein transgenic mouse models with Alzheimer disease-like pathology. Proc. Natl. Acad. Sci. USA 94, 13287-13292.
- Suo Z., Fang C., Crawford F. and Mullan M. (1997). Superoxide free radical and intracellular calcium mediate A beta (β1-42) induced endothelial toxicity. Brain Res. 762, 144-152.
- Sutton E.T., Hellermann G.R. and Thomas T. (1997). Beta-amyloidinduced endothelial necrosis and inhibition of nitric oxide production. Exp. Cell Res. 230, 368-376.
- Suzuki N., Iwatsubo T., Odaka A., Ishibashi Y., Kitada C. and Ihara Y. (1994). High tissue content of soluble ß1-40 is linked to cerebral amyloid angiopathy. Am. J. Pathol. 145, 452-460.

Tagliavini F., Ghiso J., Timmers W.F., Giaccone G., Bugiani O. and

Frangione B. (1990). Coexistence of Alzheimer's amyloid precursor protein and amyloid protein in cerebral vessel walls. Lab. Invest. 62, 761-767.

- Thomas T., Sutton E.T., Hellermann A. and Price J.M. (1997). Betaamyloid-induced coronary artery vasoactivity and endothelial damage. J. Cardiovasc. Pharmacol. 30, 517-522.
- Tomonaga M. (1981). Cerebral amyloid angiopathy in the elderly. J Am. Geriat. Soc. 24, 151-157.
- Uchihara T., Haruhiko A., Kondo H. and Ikeda K. (1997). Activated microglial cells are colocalized with perivascular deposits of amyloidß protein in Alzheimer's disease brain. Stroke 28, 1948-1950.
- Uno H., Alsum P.B., Dong S., Richardson R., Zimbric M.L., Thieme C.S. and Houser W.D. (1996). Cerebral amyloid angiopathy and plaques, and visceral amyloidosis in aged macaques. Neurobiol. Aging 17, 275-282.
- Van Broeckhoven C., Haan J., Bakker E., Hardy J.A., Van Hul W., Wehnert A., Vegter-Van der Vlis M. and Roos R.A.C. (1990). Amyloid β-protein precursor gene and hereditary cerebral hemorrhage with amyloidosis (Dutch). Science 248, 1120-1122.
- Van Duinen S.G., Castaso E.M., Prelli F., Bots G.T.A.B., Luyendijk W. and Frangione B. (1987). Hereditary cerebral hemorrhage with amyloidosis in patients of Dutch origin is related to Alzheimer's disease. Proc. Natl. Acad. Sci. USA 84, 5991-5994.
- Van Nostrand W.E., Melchor J.P. and Ruffini L. (1998). Pathologic amyloid beta-protein cell surface fibril assembly on cultured human cerebrovascular smooth muscle cells. J. Neurochem. 70, 216-223.
- Vidal R., Garzuly F., Budka H., Lalowski M., Linke R.P., Brittig F., Frangione B. and Wisniewski T. (1996). Meningocerebrovascular amyloidosis associated with a novel transthyretin mis-sense mutation at codon 18 (TTRD 18G). Am. J. Pathol. 148, 361-366.
- Vinters H.V. (1987). Cerebral amyloid angiopathy: a critical review. Stroke 18, 311-324.
- Vinters H.V. (1992). Cerebral amyloid angiopathy. In: Stroke: Pathophysiology, diagnosis and management. Barnett H.J.M, Mohr J.P., Stein B.M. and Yatsu F.M. (eds). Churchill Livingstone. New York. pp 821-858.
- Vinters H.V. and Gilbert J.J. (1983). Incidence and complications in the aging brain. II. The distribution of amyloid vascular changes. Stroke 14, 924-928.
- Vinters H.V., Nishimura G.S., Lenard Secor D. and Pardridge W.M. (1990). Immunoreactive A4 and gamma-trace peptide colocalization in amyloidotic arteriolar lesions in brains of patients with Alzheimer's disease. Am. J. Pathol. 137, 233-240.
- Walker L.C. (1993). Comparative neuropathology of aged nonhuman primates. Neurobiol. Aging 14, 667.
- Walker L.C. (1997). Animal models of cerebral beta-amyloid angiopathy. Brain Res. Rev. 30, 70-84.
- Walker L.C., Masters C., Beyreuther K. and Price D.L. (1990). Amyloid in the brains of aged squirrel monkeys. Acta Neuropathol. 80, 381-387.
- Warzok R.W., Kessler C., Apel G., Schwarz A., Egensperger R., Schreiber D., Herbst E.W., Wolf E., Walther R. and Walker L.C. (1998). Apolipoprotein E4 promotes incipient Alzheimer pathology in the elderly. Alzheimer Dis. Assoc. Disord. 12, 33-39.
- Wattendorff A.R., Frangione B., Luyendijk W. and Bots G.T.A.M. (1995). Hereditary cerebral haemorrhage with amyloidosis, Dutch type

(HCHWA-D): clinicopathological studies. J. Neurol. Neurosurg. Psychiat. 58, 699-705.

- Wei L., Walker L.C. and Levy E. (1996). Cystatin C: Icelandic-like mutation in an animal model of cerebrovascular ß-amyloidosis. Stroke 27, 2080-2085.
- Weisgraber K.H., Pitas R.E. and Mahley R.W. (1994). Lipoproteins, neurobiology, and Alzheimer's disease: structure and function of apolipoprotein E. Curr. Opin. Struct. Biol. 4, 507-515.
- Wisniewski H., Frackowiak J. and Mazur-Kolecka B. (1995). In vitro production of β-amyloid in smooth muscle cells isolated from amyloid angiopathy-affected vessels. Neurosci. Lett. 183, 1-4.
- Wisniewski H.M., Fraçkowiak J., Zóltowska A. and. Kim K.S. (1994). Vascular β-amyloid in Alzheimer's disease angiopathy is produced by proliferating and degenerating smooth muscle cells. Int. J. Clin. Exp. Invest.1, 8-16.
- Wisniewski H.M. and Wiegel J. (1994). B-Amyloid formation by myocytes of leptomeningeal vessels. Acta Neuropathol. 87, 233-241.
- Wisniewski T., Ghiso J. and Frangione B. (1991). Peptides homologous to the amyloid protein of Alzheimer's disease containing a glutamine for glutamic acid substitution have accelerated amyloid fibril formation. Biochem. Biophys. Res. Commun. 179, 1247-1254.
- Wisniewski T., Lalowski M., Bobik M., Russell M., Strosznajders J. and Frangione B. (1996). Amyloid ß 1-42 deposits do not lead to Alzheimer's neuritic plaques in aged dogs. Biochem. J. 313, 575-580.
- Wong C.W., Quaranta V. and Glenner G.G. (1985). Neuritic plaques and cerebrovascular amyloid in Alzheimer disease are antigenically related. Proc. Natl. Acad. Sci. USA 82, 8729-3872.
- Wu D., Yang J. and Pardridge W.M. (1997). Drug targeting of a peptide radiopharmaceutical through the primate blood-brain barrier *in vivo* with a monoclonal antibody to the human insulin receptor. J. Clin. Invest. 100, 1804-1812.
- Yamada M., Tsukagoshi H., Otomo E. and Hayakawa M. (1987). Cerebral amyloid angiopathy in the aged. J. Neurol. 234, 371-376.
- Yamaguchi H., Yamazaki T., Lemere C.A., Frosch M.P. and Selkoe D.J. (1992). Beta amyloid is focally deposited within the outer basement membrane in the amyloid angiopathy of Alzheimer's disease. Am. J. Pathol. 141, 249-259.
- Zlokovic B.V. (1996). Cerebrovascular transport of Alzheimer's amyloid β and apolipoproteins J and E: possible anti-amyloidogenic role of the blood-brain barrier. Life Sci. 59, 1483-1497.
- Zlokovic B.V., Ghiso J., Mackic J.B., McComb J.G., Weiss M.H. and Frangione B. (1993). Blood-brain barrier transport of circulating Alzheimer's amyloid B. Biochem. Biophys. Res. Commun. 197, 1034-1040.
- Zlokovic B.V., Martel C.L., Matsubara E., McComb J.G., Zheng G., McCluskey R.T., Frangione B. and Ghiso J. (1996). Glycoprotein 330/megalin: Probable role in receptor-mediated transport of apolipoprotein J alone and in a complex with Alzheimer disease amyloid ß at the blood-brain and blood-cerebrospinal fluid barriers. Proc. Natl. Acad. Sci. USA 93, 4229-4234.
- Zlokovic B.V., Wisniewski T., Walker L.C., McComb J.G., Ghiso J. and Frangione B. (1997). On Alzheimer's amyloid β peptide transport at the blood-brain barrier. J. Clin. Invest. 100, 1804-1812.

Accepted November 18, 1998